

Original Research

## Mandibular reconstruction with non-vascularized bone graft in a double bridging technique

\*Obitade Sunday Obimakinde<sup>1</sup>, Sunday Ogunsuyi Popoola<sup>2</sup>, Kehinde.Olubukola Ojo<sup>3</sup>, Moruf Babatunde Yusuf<sup>2</sup>, John Adetunji Omotayo<sup>4</sup>, Akinwale Olaleye Akinbade<sup>5</sup>

<sup>1</sup> Oral and Maxillofacial Surgery Department, College of Medicine, Ekiti State University/ Ekiti State University Teaching Hospital, Ado-Ekiti, Nigeria. <sup>2</sup>Orthopaedic and Trauma Surgery, Department of Surgery, College of Medicine, Ekiti State University/ Ekiti State University Teaching Hospital, Ado-Ekiti, Nigeria. <sup>3</sup>Oral Medicine, College of Medicine and Health Sciences, Afe Babalola University, Ado-Ekiti, Nigeria <sup>4</sup>Anatomic Pathology Department, Faculty of Basic Clinical Sciences, College of Medicine, Ekiti State University, Ado-Ekiti, Nigeria, <sup>5</sup>Oral and Maxillofacial Surgery Department, Federal Teaching Hospital, Ido-Ekiti, Nigeria.

### Supplementary Files: Images



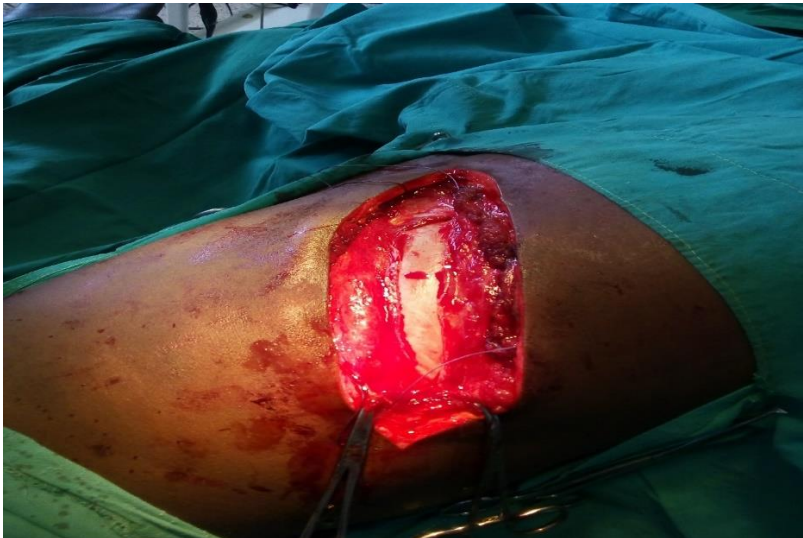

Figure 3: Rib graft exposed intraoperatively



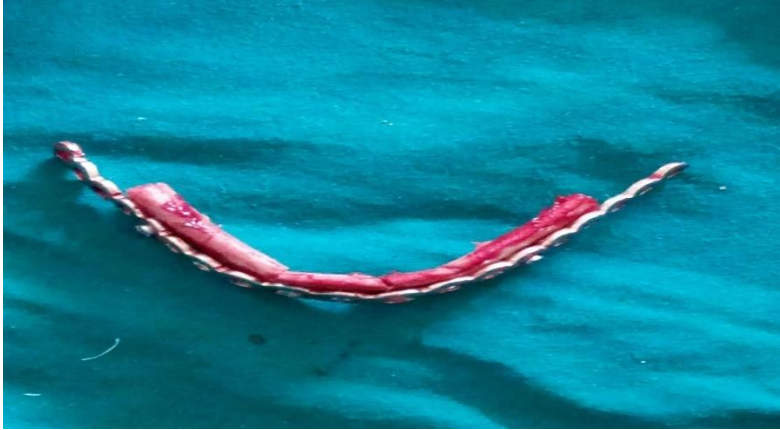

**Figure 4: Bone graft adapted to the reconstruction plate**



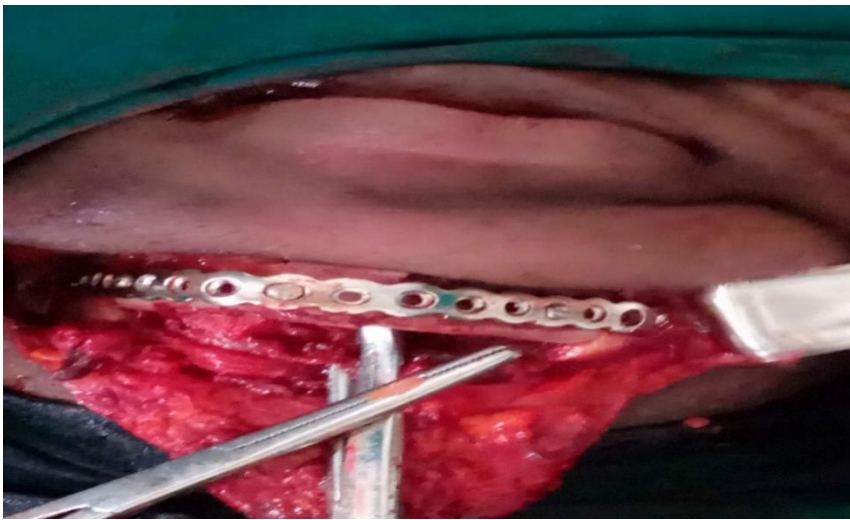

**Figure 5: Bone graft being secured to the remaining part of the mandible**



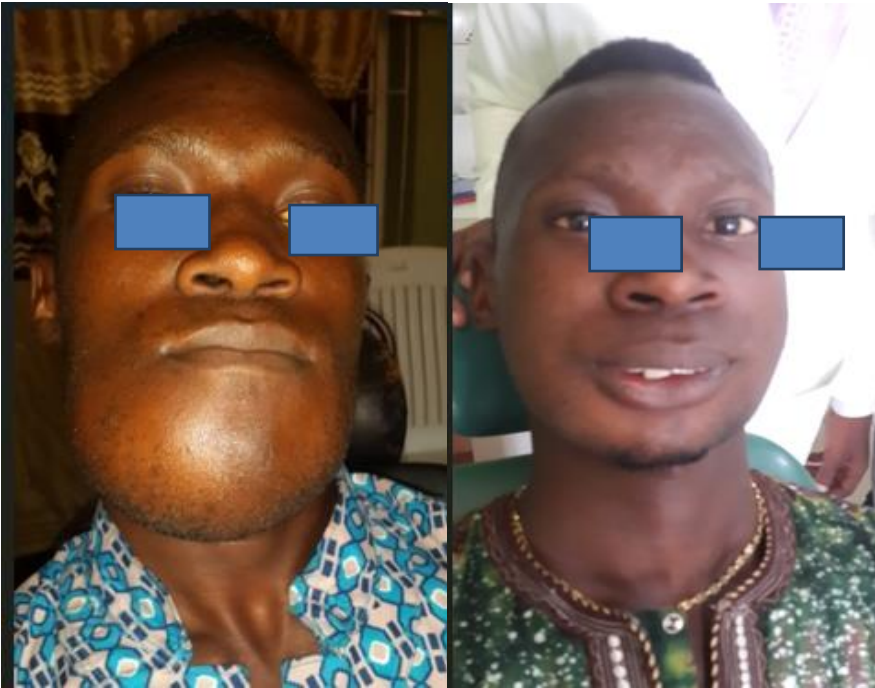

Figure 6: Full face preoperative and postoperative pictures of one of our patients



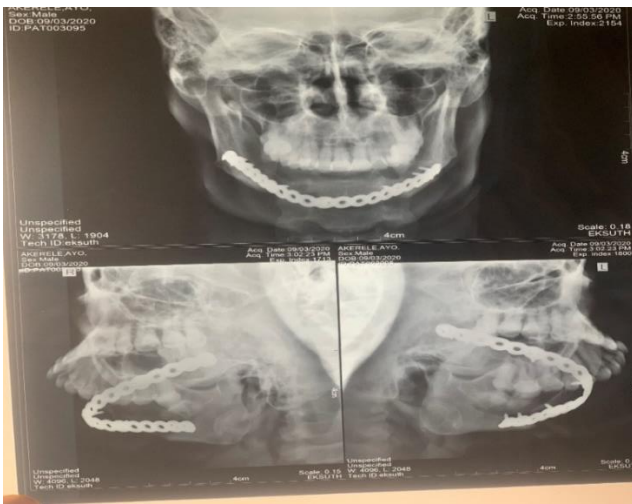

Figure 7. Postoperative radiographs of the patient in Figure 6.

**\*Correspondence:** Obitade. S Obimakinde. Oral and Maxillofacial Surgery Department, College of Medicine, Ekiti State University/ Ekiti State University Teaching Hospital, Ado-Ekiti, Nigeria. **Email:** [obitade.obimakinde@eksu.edu.ng](mailto:obitade.obimakinde@eksu.edu.ng)

**How to cite:** Obimakinde OS, Popoola SO, Ojo KO, Yusuf MB, Omotayo JA, Akinbade AO. Mandibular reconstruction with non-vascularized bone graft in a double bridging technique. Niger Med J 2025; 66 (1):91-98. <https://doi.org/10.71480/nmj-v66i1.581>.